OMUZ VE KOLUN ARKA BÖLGESİ

Dr. Selçuk TUNALI
TOBB ETÜ, 25 Eylül 2014

Duyu Sinirleri

- * N. supraclavicularis (Pl. br.)
- * N. cutaneus brachii lat. sup. (n. axillaris)
- * N. cutaneus brachii med. (Pl. br.)
- * N. cutaneus brachii post. (n. radialis)
- * N. cutaneus antebrachii post. (n. radialis)

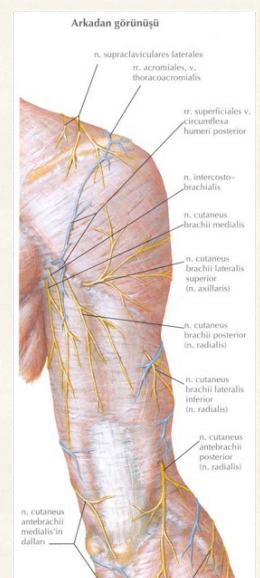

3



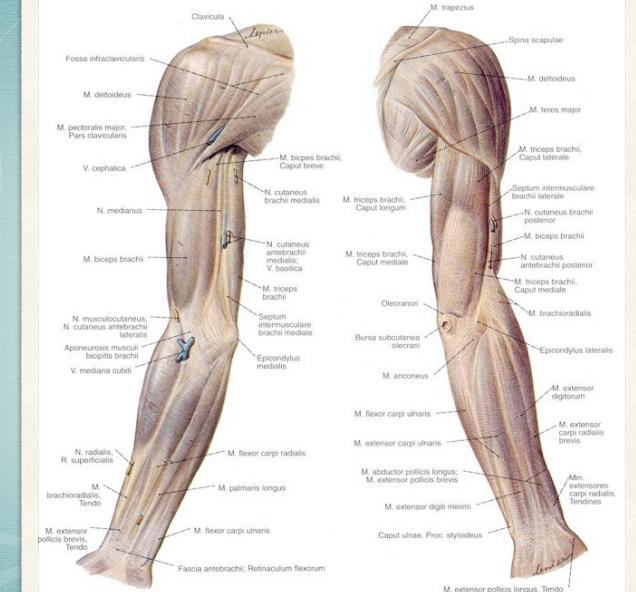

2

Selçuk Tunali, MD, PhD



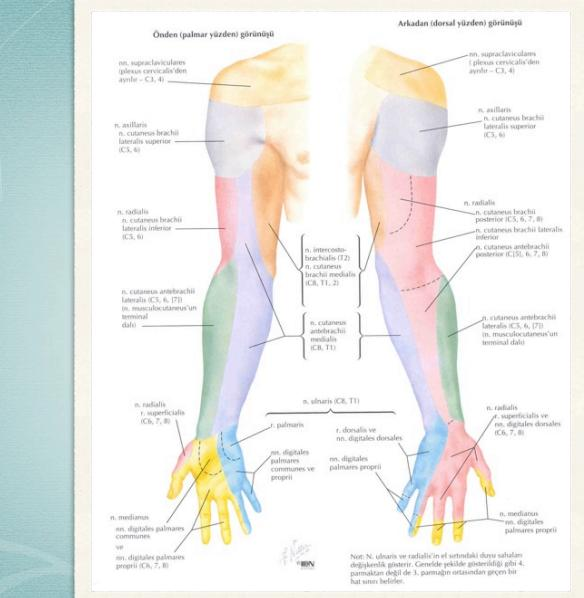

4

Selçuk Tunali, MD, PhD



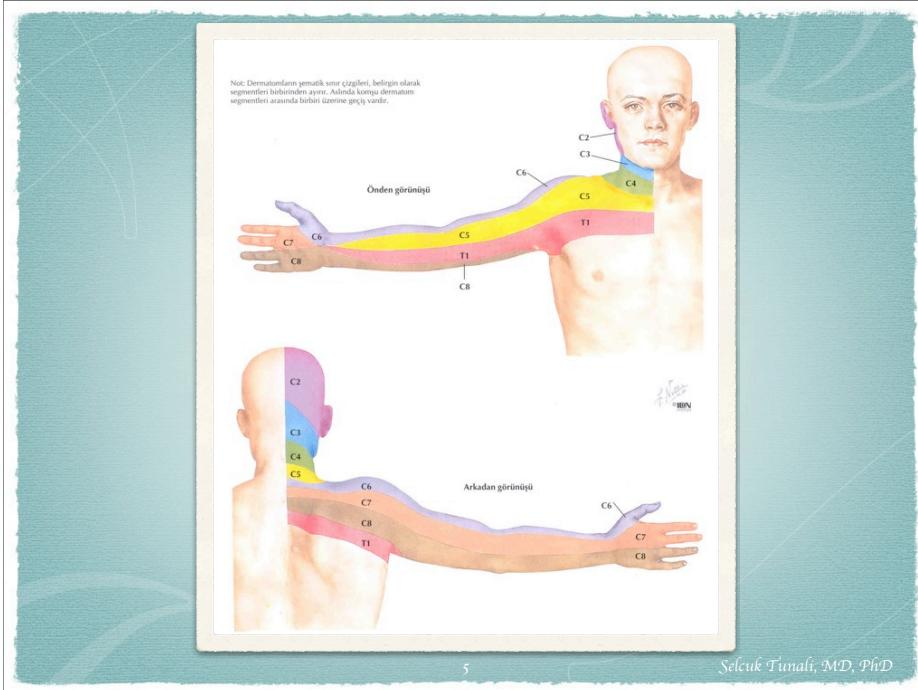

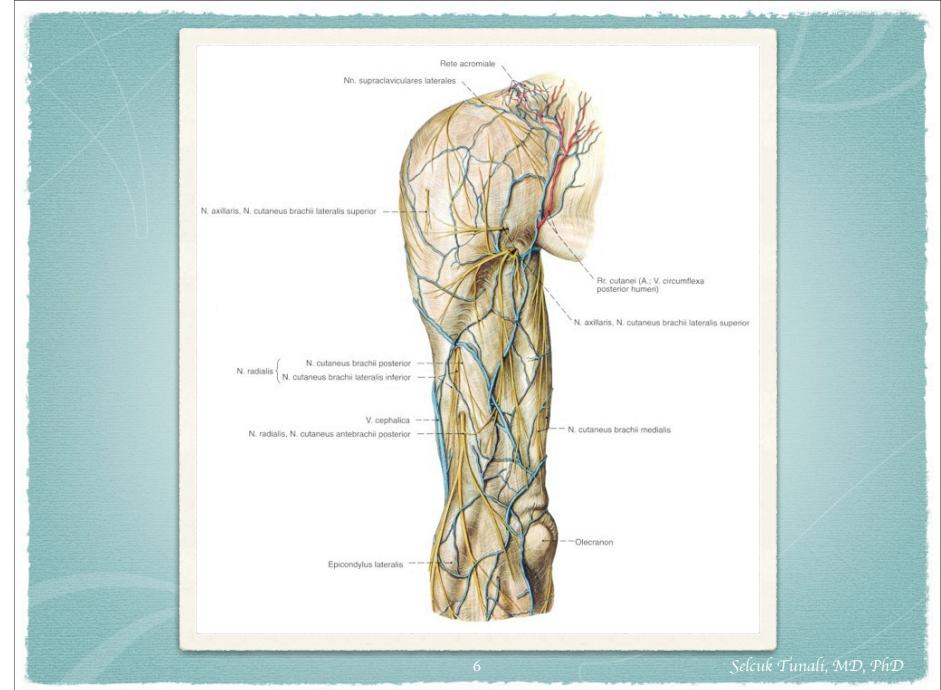

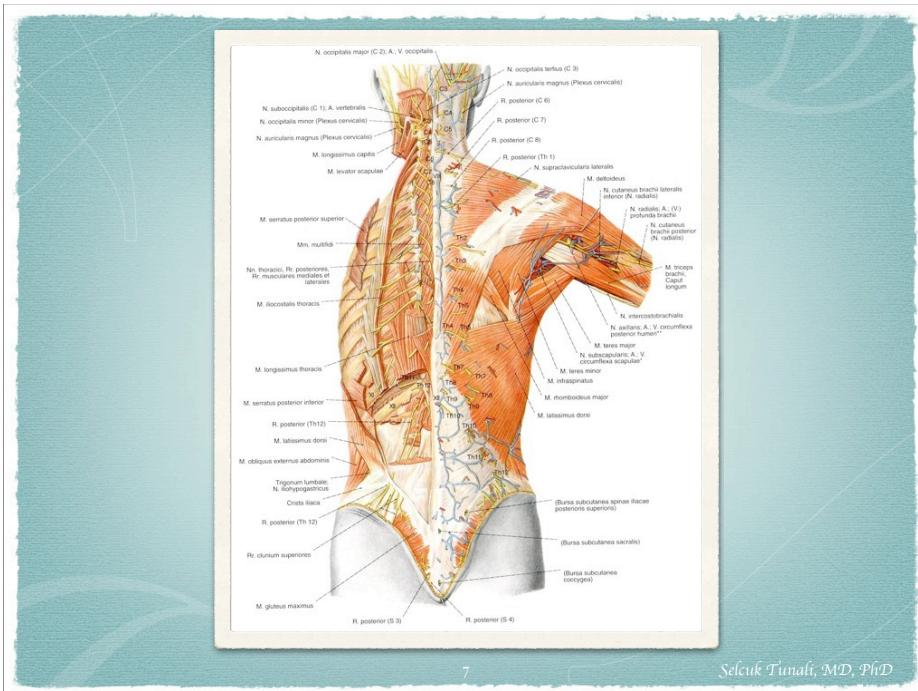

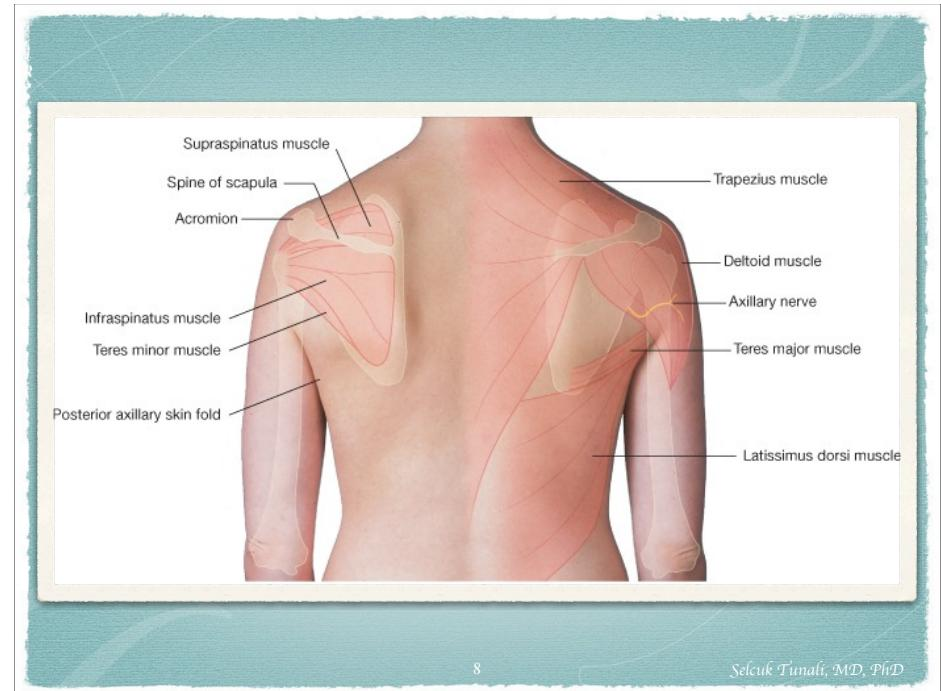

M. Deltoideus

- * O: ars clavicularis / acromialis / spinalis
 - * İ: tuberositas deltoidea
 - * N. axillaris
 - * Ön: fleks./iç rot.
 - * Arka: ekst./dış rot.
 - * Orta: 15-90 derece abd.

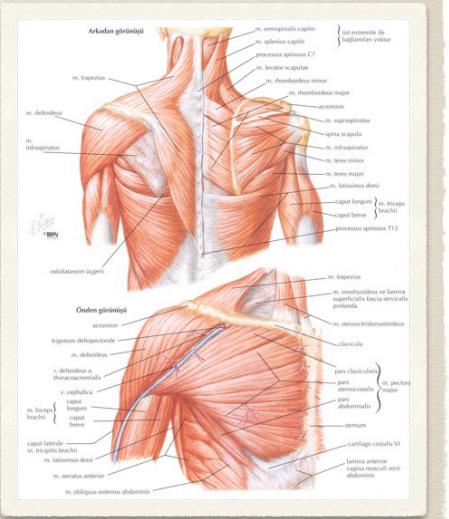

9

Selcuk Tunali, MD, PhD

M. Infraspinatus

- * O: fossa infraspinata
 - * İ: tuberculum majus
 - * N. suprascapularis
 - * Kola dış rotasyon

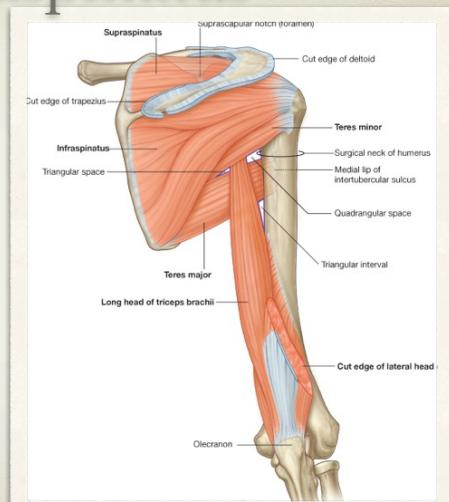

11

Selcuk Tunali, MD, PhD

M. Supraspinatus

- * O: fossa supraspinata
 - * İ: tuberculum majus
 - * N. suprascapularis
 - * İlk 15 derece abd.

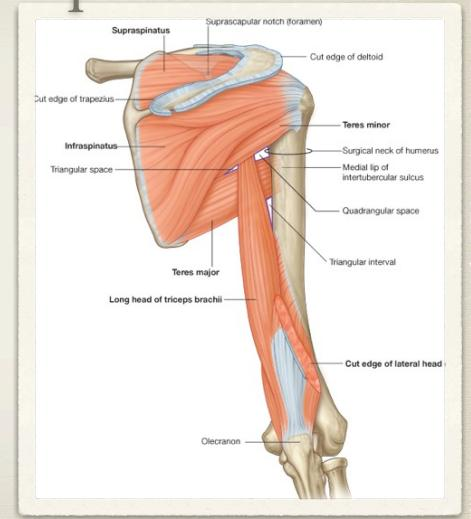

II

Selcuk Tunali, MD, PhD

M. Teres Minor

- * O: scapula lat. kenar
 - * İ: tuberculum majus
 - * N. axillaris
 - * Kola dış rotasyon

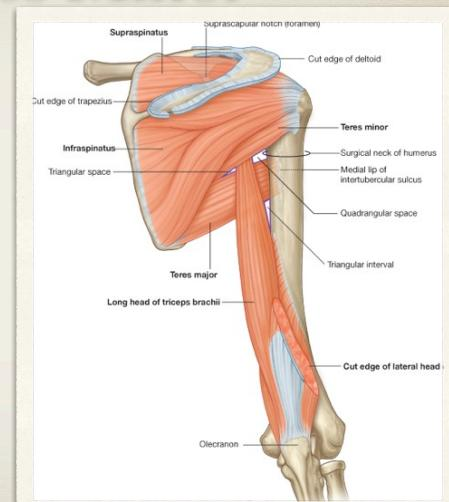

1

Selcuk Tunali, MD, PhD

M. Teres Major

- * O: scapula angulus inf.
- * İ: crista tuberculi minoris
- * N. subscapularis
- * Kola adduksiyon ve iç rotasyon



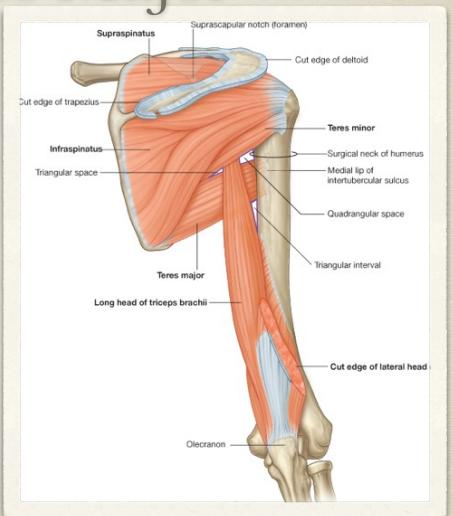

13

Selçuk Tunalı, MD, PhD



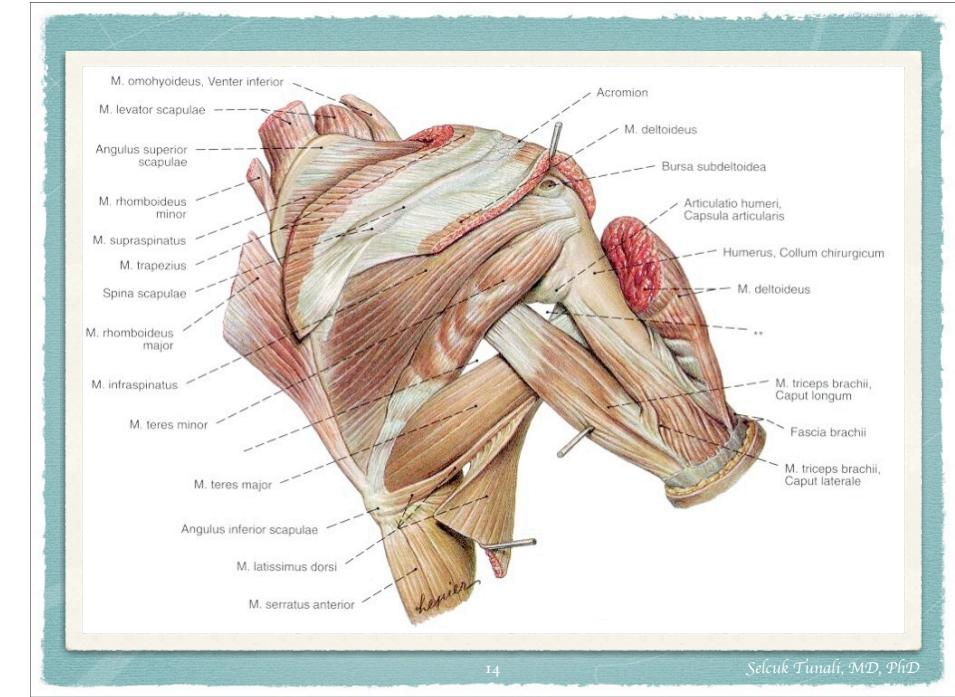

14

Selçuk Tunalı, MD, PhD



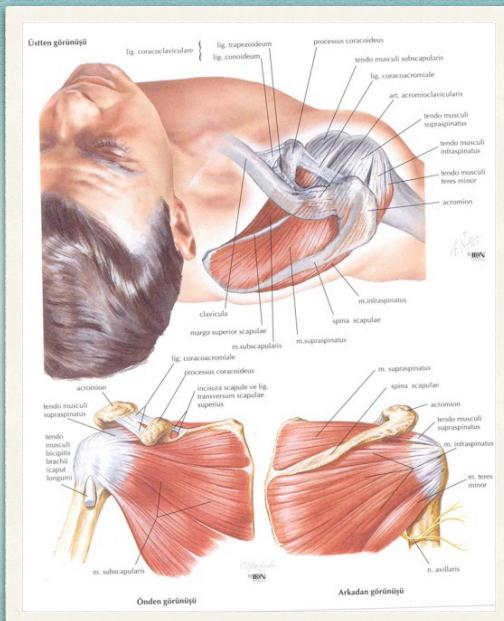

15

Selçuk Tunalı, MD, PhD

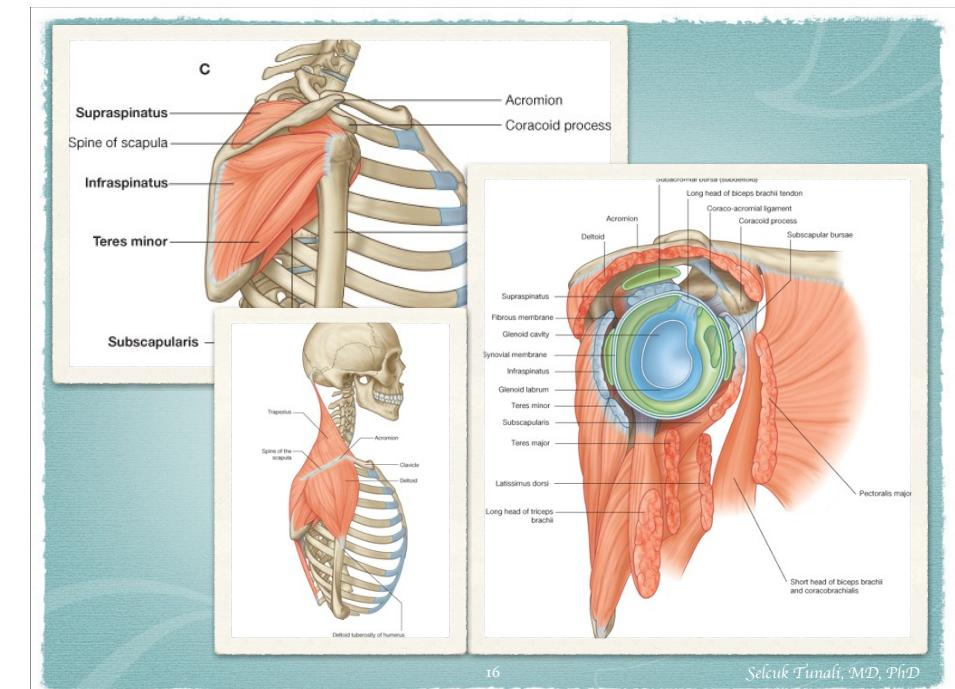

16

Selçuk Tunalı, MD, PhD

M. Triceps Brachii

- * Caput longum: tuberculum infraglenoidale
- * Caput lat./med.: sulcus nervi radialis
- * I: olecranon, fascia antebrachii
- * N. radialis
- * Öncola ekstansiyon
- * Caput longum: kola ekst./add.



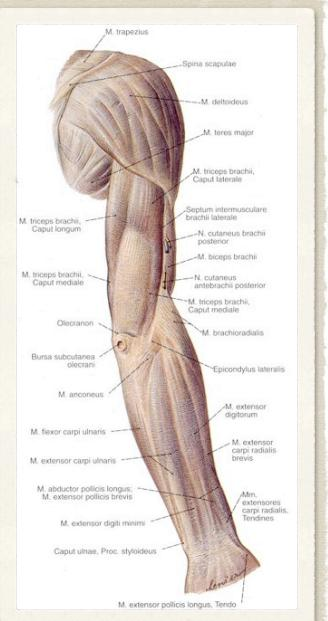

17

Selçuk Tunalı, MD, PhD

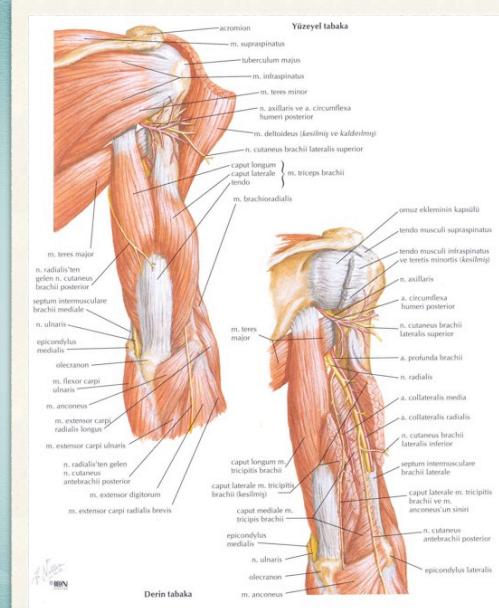

18

Selçuk Tunalı, MD, PhD

M. Anconeus

- * o: epicondylus lat.
- * i: olecranon lat., ulna
- * N. radialis
- * Önkol ekstansiyonuna yardım???



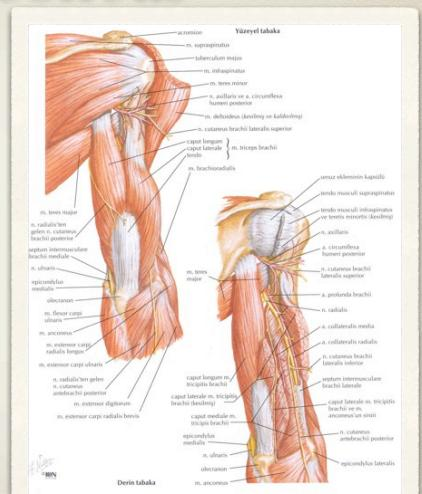

19

Selçuk Tunalı, MD, PhD

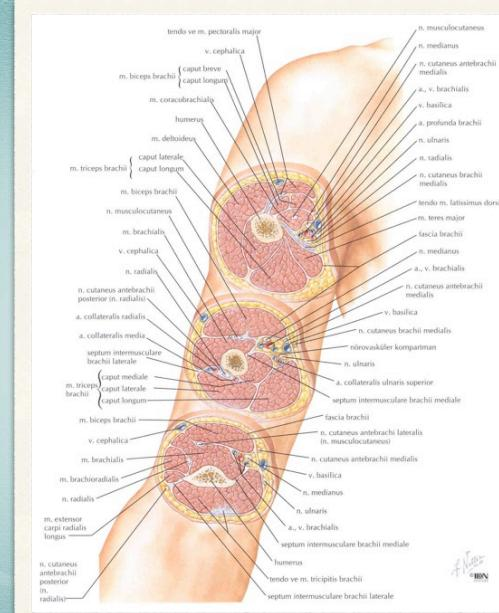

20

Selçuk Tunalı, MD, PhD



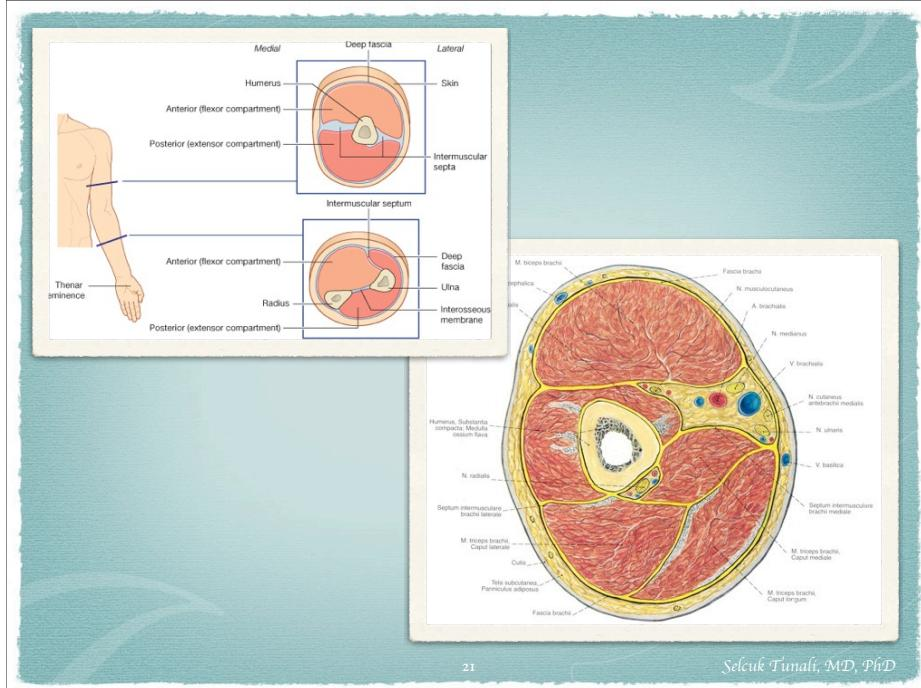

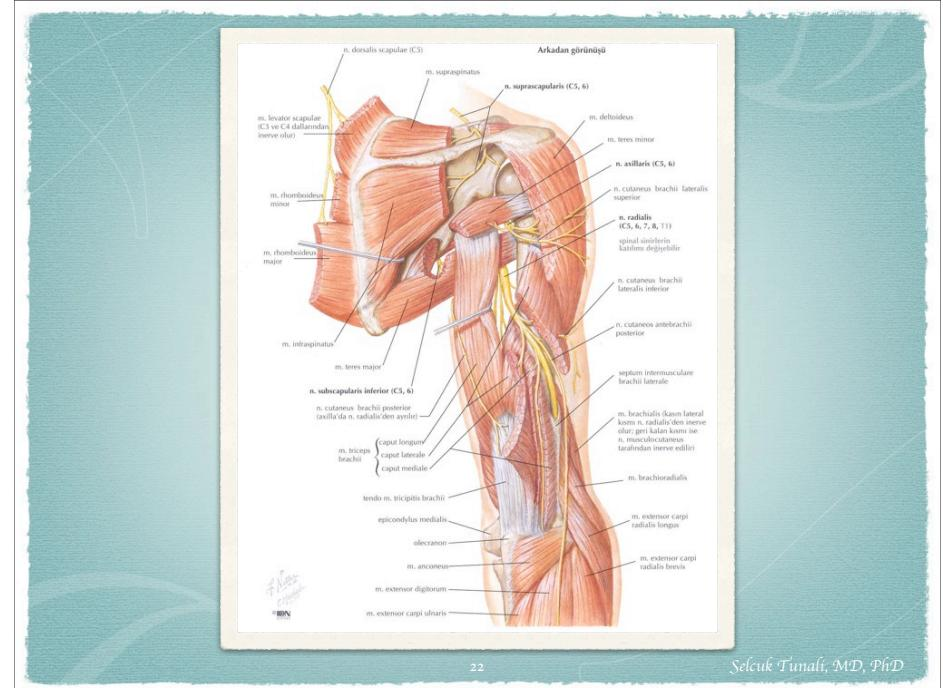

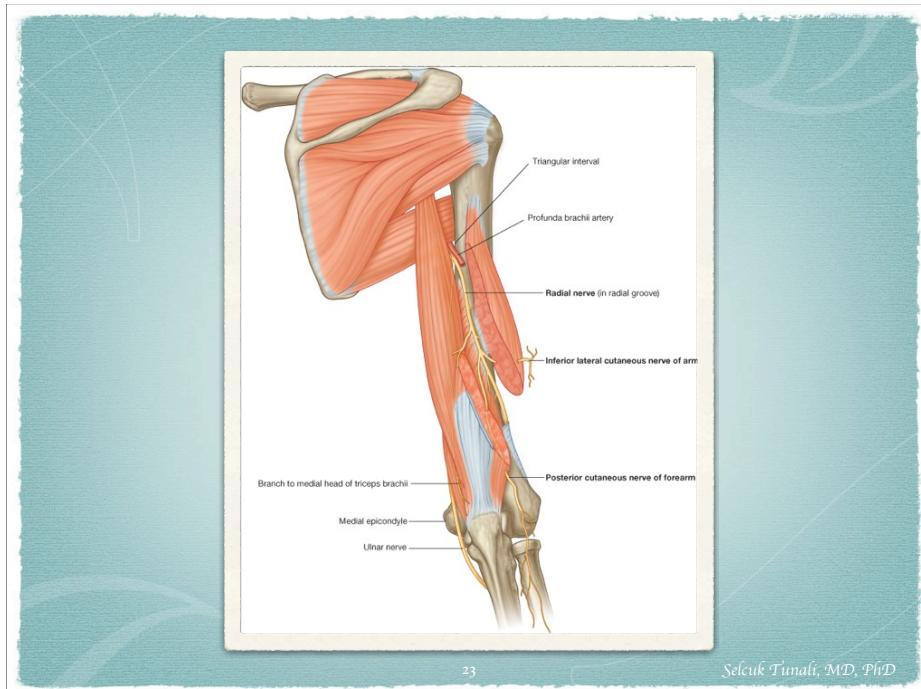

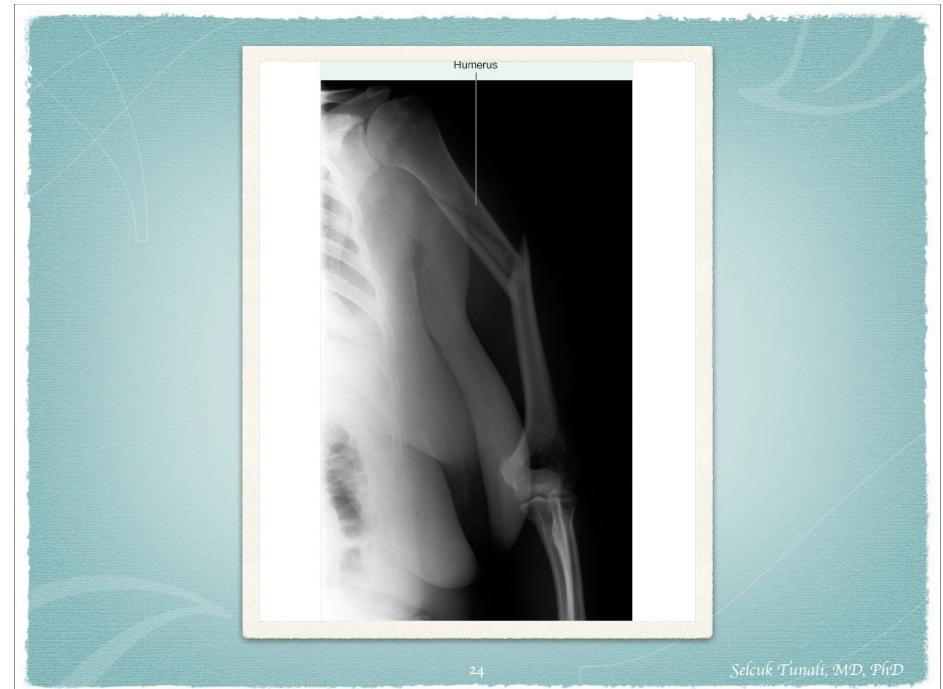

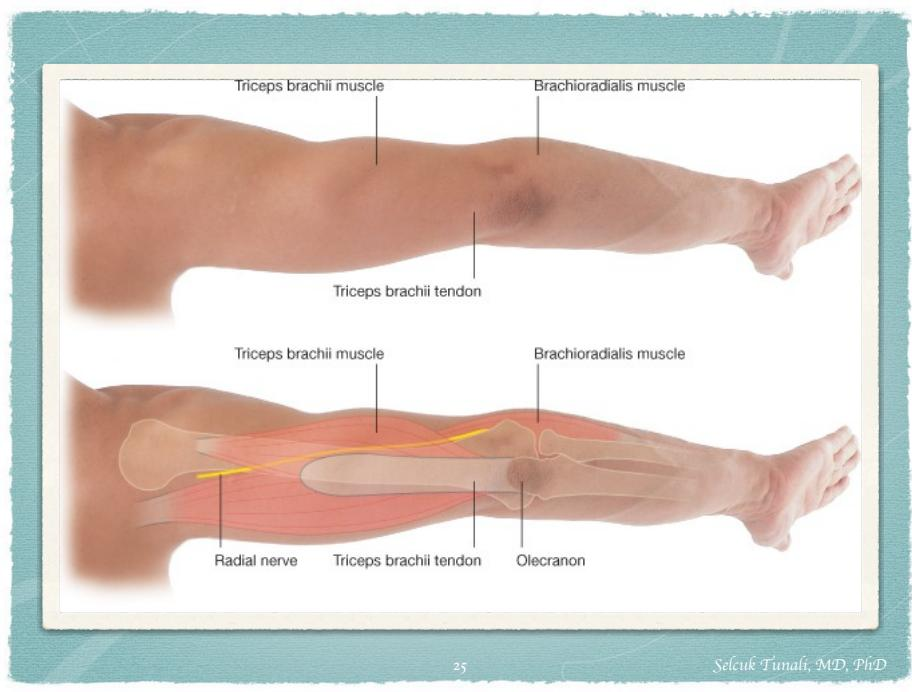

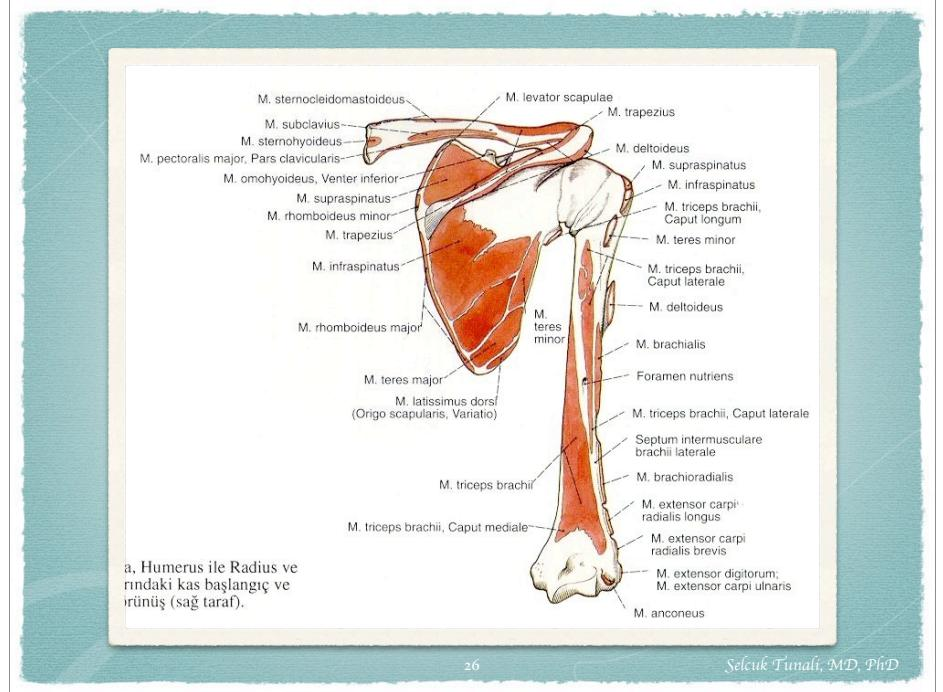

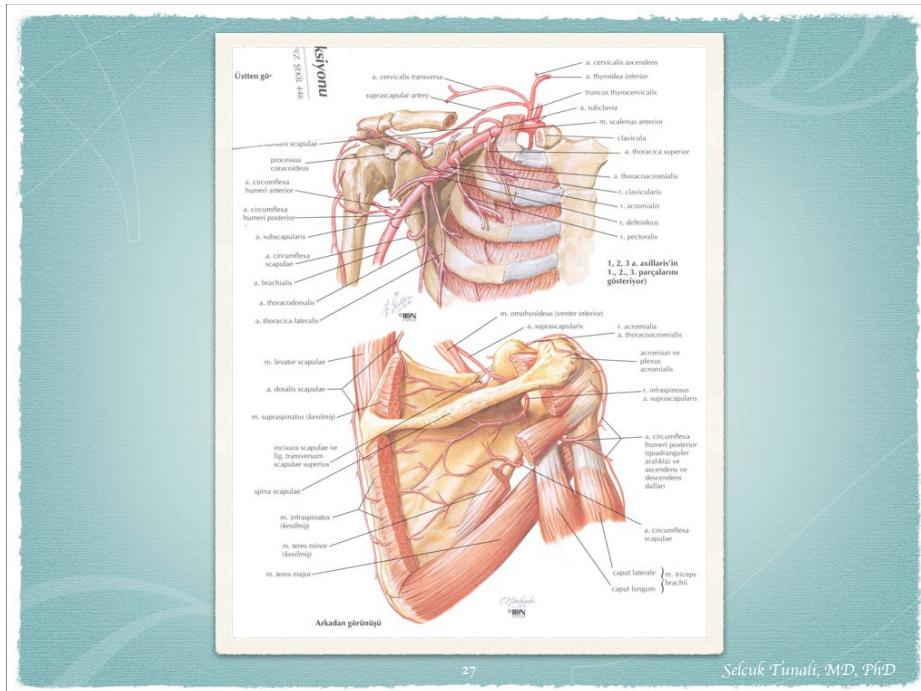

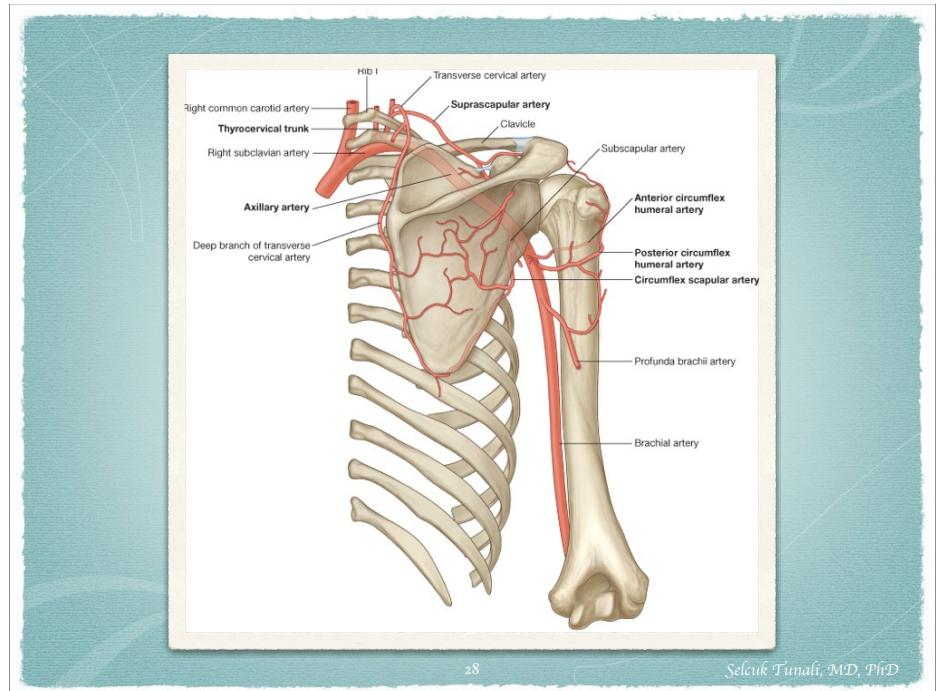

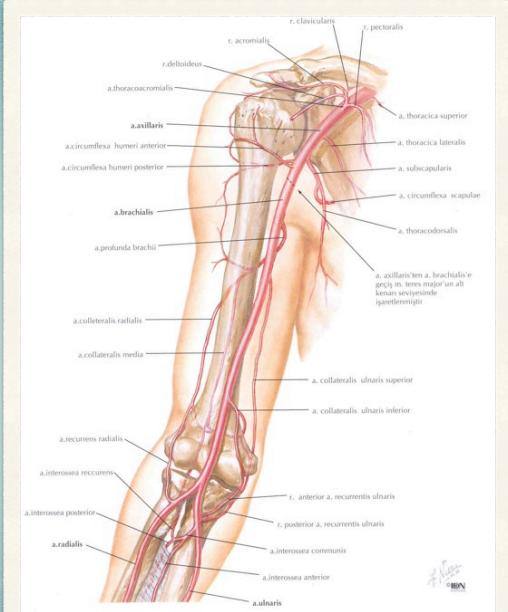

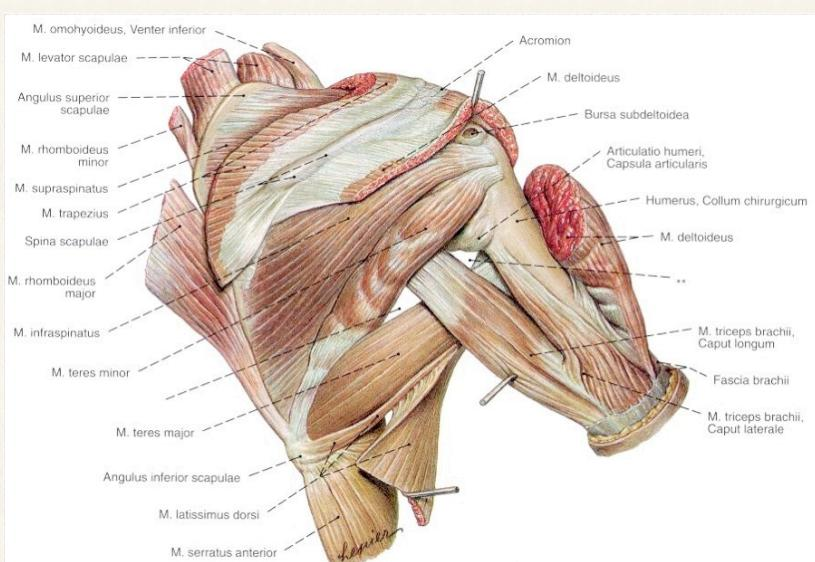

33

Selçuk Tunalı, MD, PhD



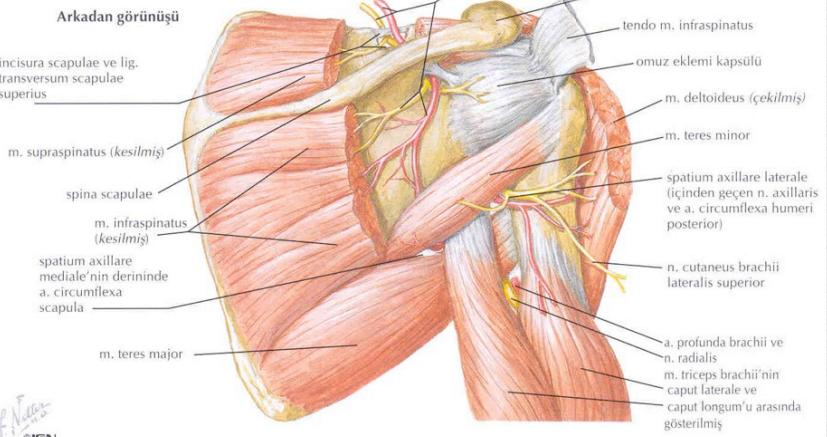

34

Selçuk Tunalı, MD, PhD

